Images in Pneumonology

Pleural Mesothelioma in a young male patient

Apostolos Voulgaridis¹, Vasiliki Apollonatou¹, Dimosthenis Lykouras¹, Achilleas Giannopoulos¹, Marianthi Iliopoulou¹, Pantelis Kraniotis², Kiriakos Karkoulias¹, Konstantinos Spiropoulos¹

A 33-year-old male smoker, was admitted to our hospital for the investigation of prolonged fever and unilateral pleural effusion (Figures 1, 2).

The patient underwent video-assisted thoracoscopy (VATS), where extensive parietal pleural masses were present in the lower-half of the hemithorax. Biopsies were indicative of malignant tumor with morphological characteristics of epithelioid mesothelioma (Figures 3, 4).

¹Department of Pneumonology Medicine, University Hospital of Patras, Greece ²Department of Radiology, University Hospital of Patras, Greece

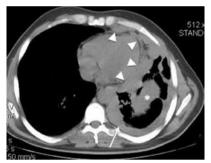

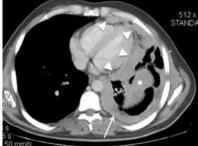

FIGURE 1, 2. There is marked thickening of the pleura on the left (white arrow). The thickening extends to the mediastinal part of the pleura (arrowheads). The markedly thickened basal/supradiaphragmatic part of the pleura can also be seen in the middle (asterisk).

FIGURE 3. Epitheloid cells with vigorous atypia and presence of mitoses plasmic immunostaining in immuno-(HEX 200).

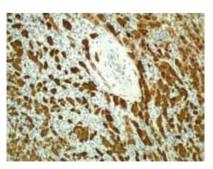

FIGURE 4. Vigorous nuclear and cytohistochemical marker Calretinin (X200).

Correspondence:

Kostas Spiropoulos Professor of Pneumonology Medicine, University Hospital of Patras Rio, Patras 26500, Greece Tel.: +302610999523, Fax: +302610999523 Email: spircos@upatras.gr